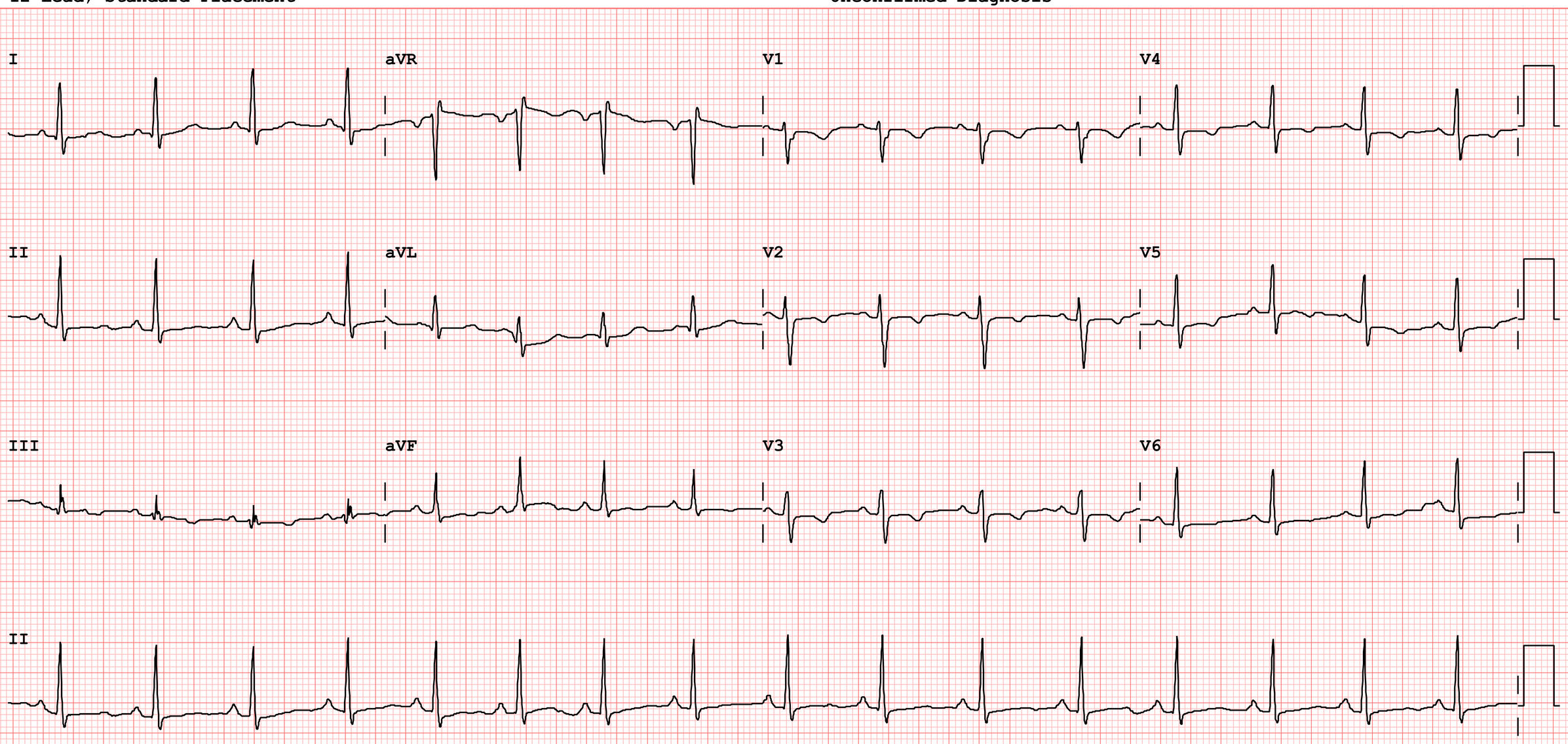
GOPAGANI SWARNALATHA 25/10/2022 11:45:26

35 Years Female SRINIVASA HEART CENTRE,HNK,WGL.

Rate	97	. SINUS RHYTHM.....normal P axis, V-rate 50- 99	
RR	619	. NONSPECIFIC T ABNRM, ANTEROLATERAL LEADS.....T <-0.10mV, I aVL V2-V6	
PR	138	. BASELINE WANDER IN LEAD(S) I,V6	
QRSD	96		
QT	334		
QTcB	425		
QTcF	392		
--AXIS--			
P	31		
QRS	33	- ABNORMAL ECG -	
T	-14		

12 Lead; Standard Placement Unconfirmed Diagnosis



Device: Speed: 25 mm/sec Limb: 10 mm/mV Chest: 10.0 mm/mV F 60~ 0.15-150 Hz 100B CL P?